

Figure 2

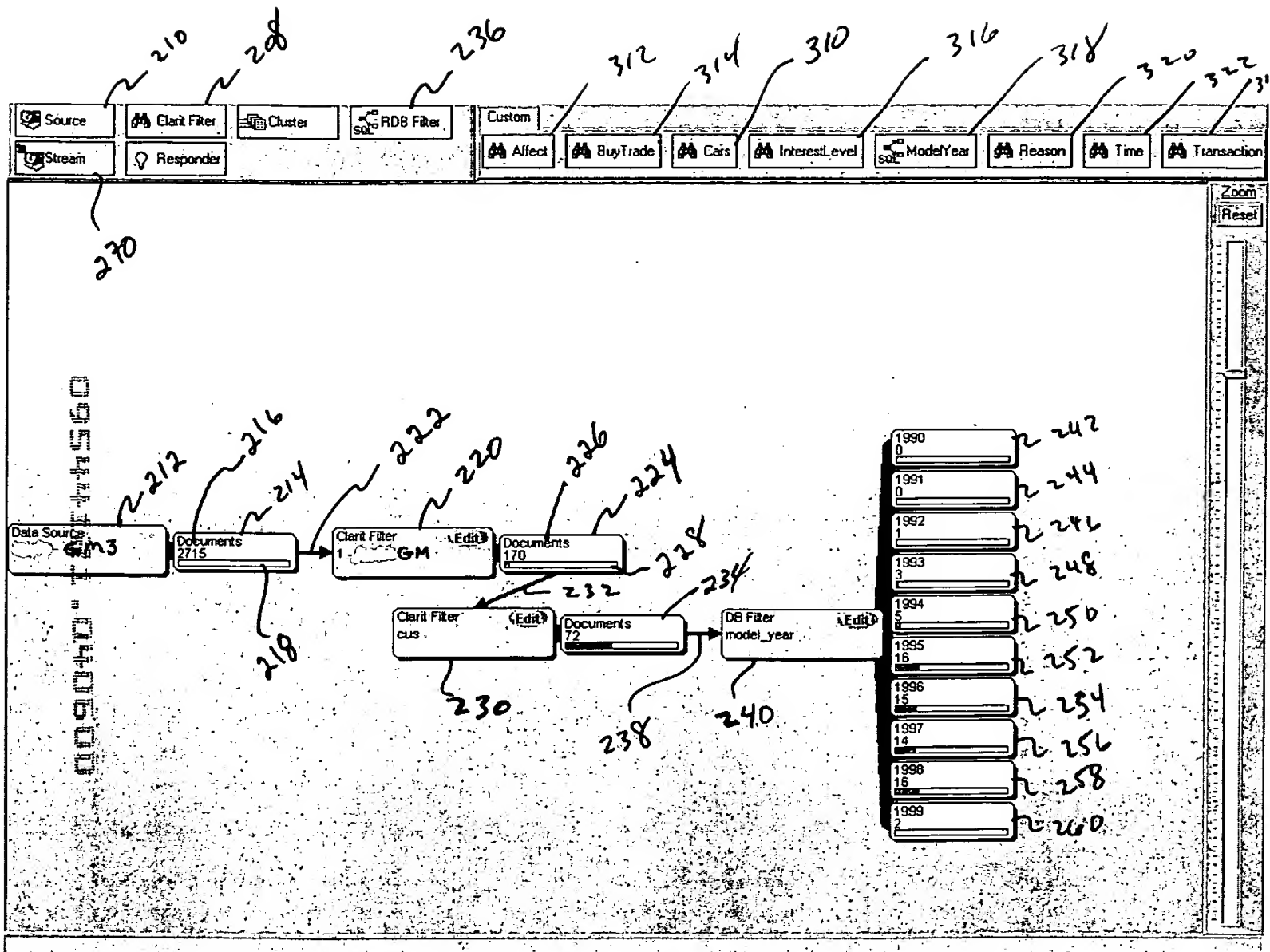

Figure 3

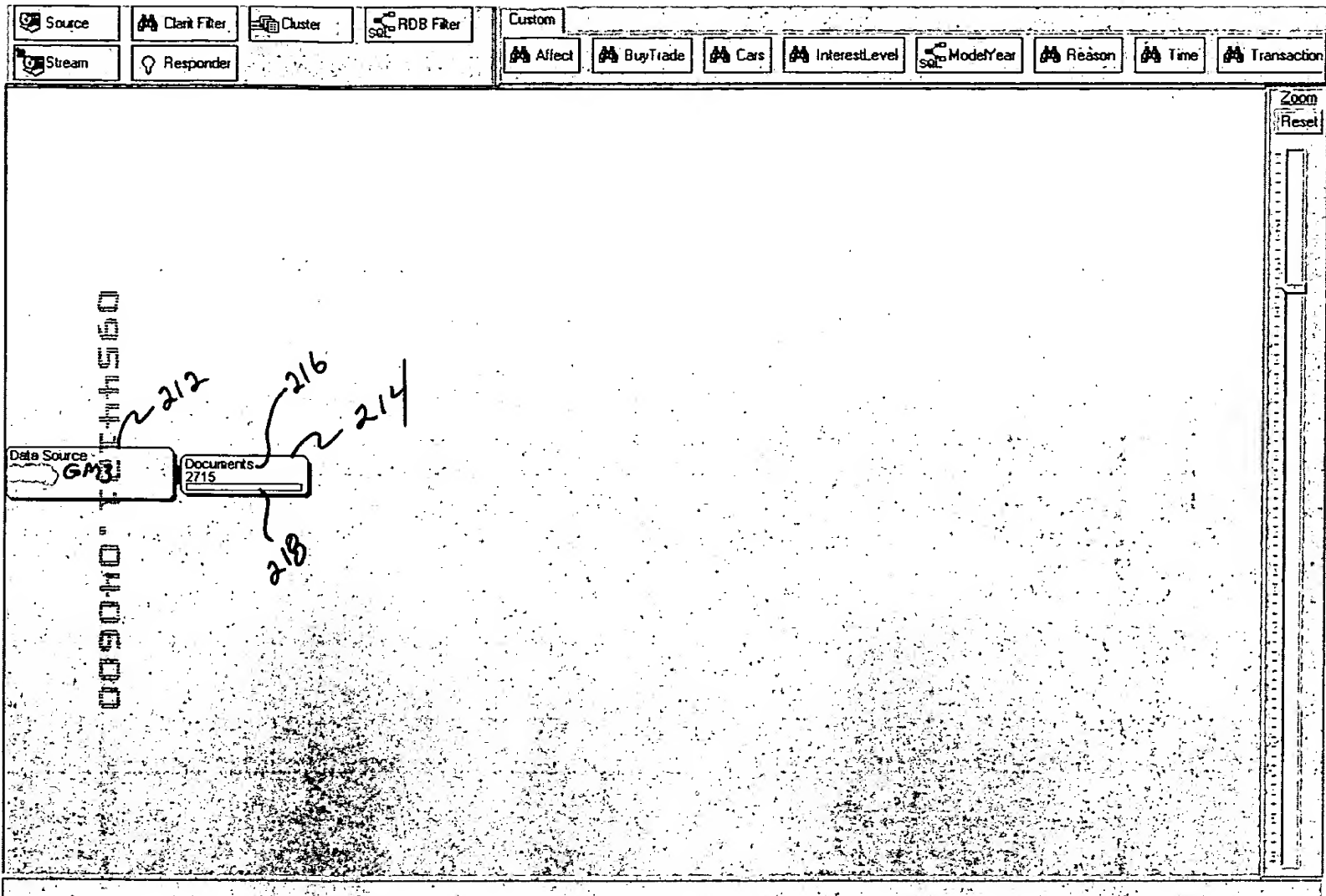

Figure 4

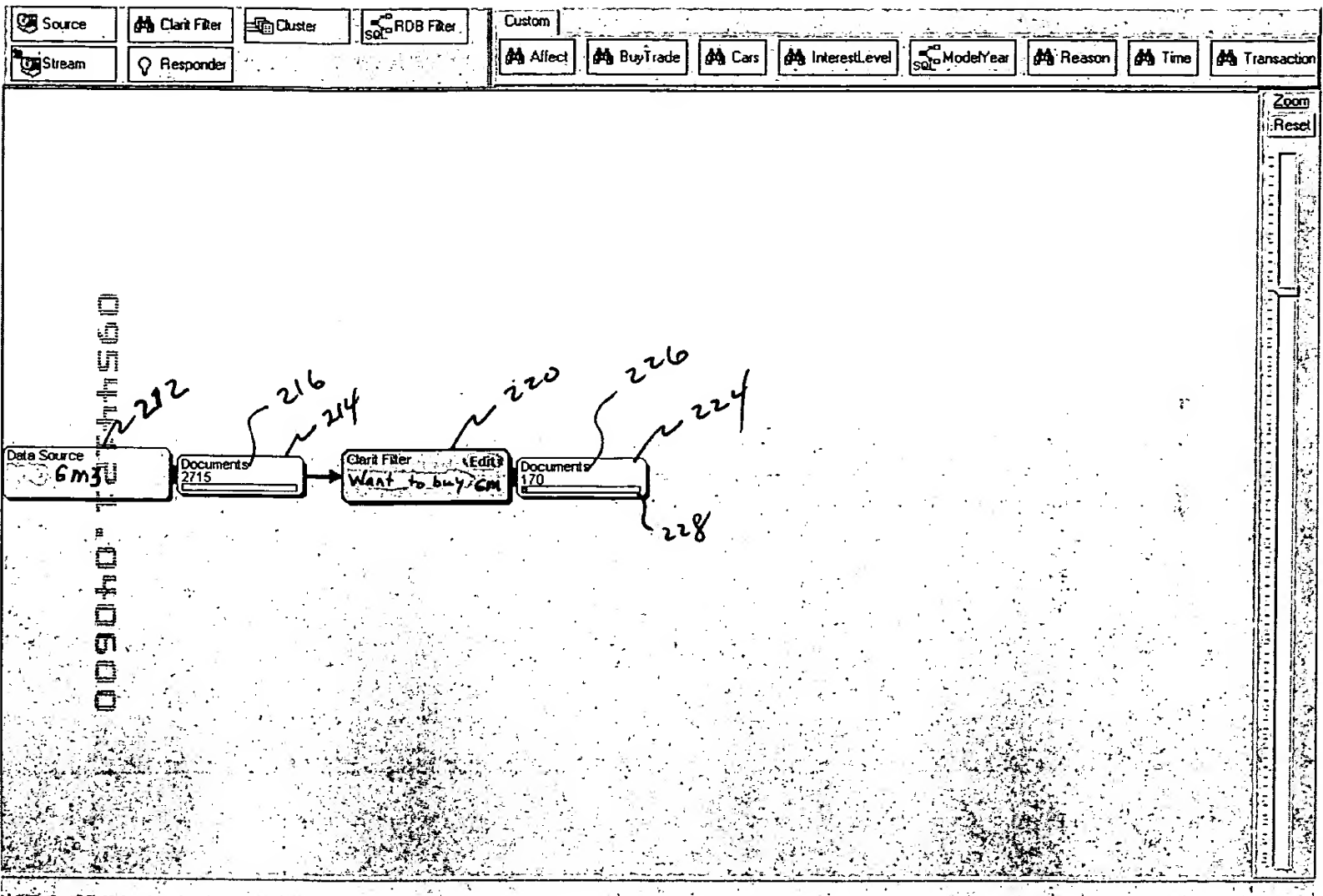

Figure 5

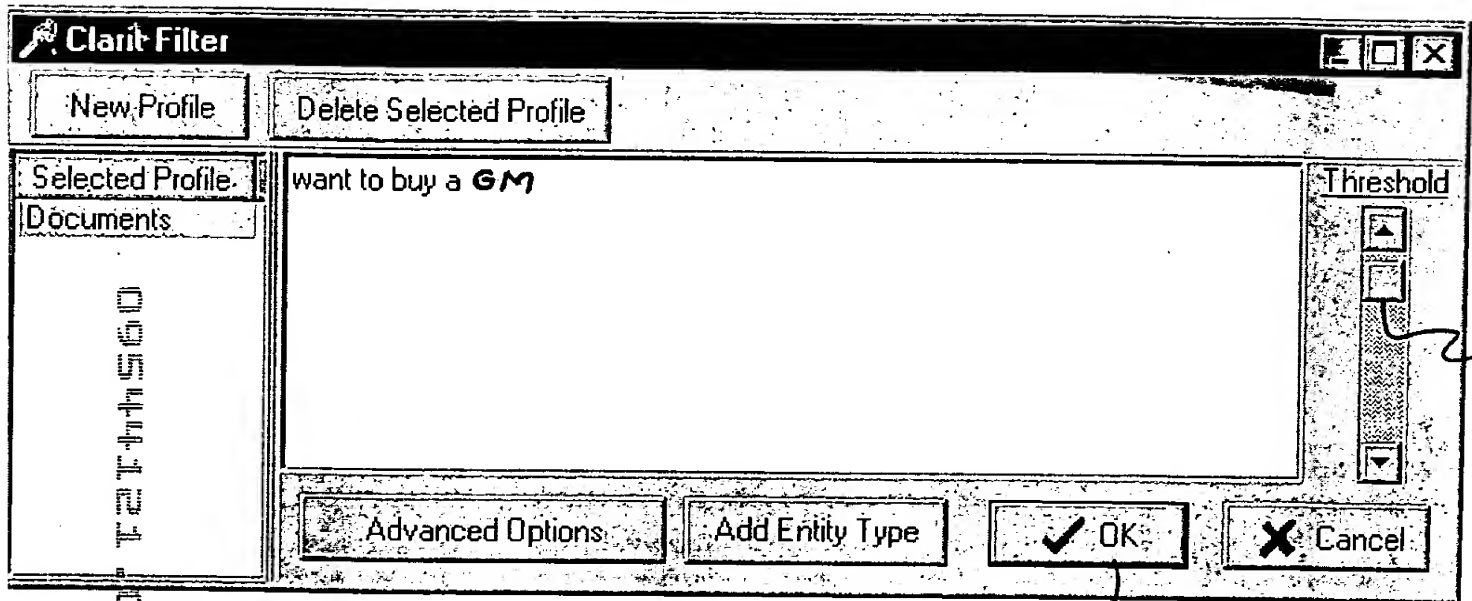


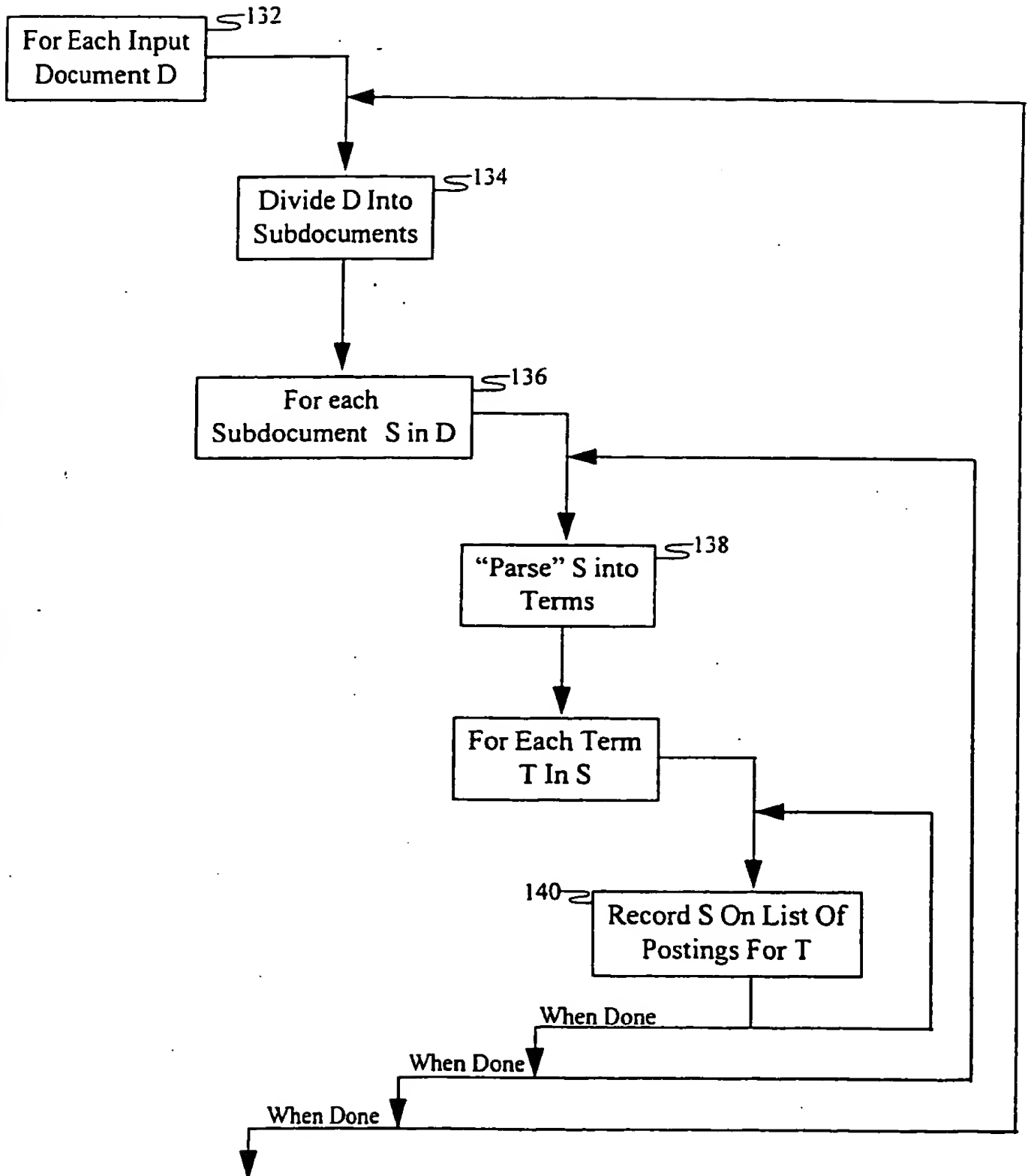

009040" T2T44560

Figure 6

*
1
\#
BW report #22:
\#
\!
-1 (pa view) () T
-1 (is) () V
-1 (compared) () V
-1 (to) () P
-1 (previous examination) () T
-1 (dated) () V
-1 (10 22 91) () X
\$
-1 (surgical clip) () T
-1 (are) () V
-1 (again) () A
-1 (seen) () V
-1 (along) () P
-1 (right mediastinum) () T
-1 (and) () C
-1 (right hilar region) () T
\$
-1 (are) () V
-1 (new surgical clip) () T
-1 (in) () P
-1 (distribution) () T
-1 (of) () P
-1 (circumflex artery) () T
-1 (as well as) () C
-1 (4 intact sternotomy wire) () T
\$
-1 (is) () V
-1 (persistent increased right paramediastinal opacity) () T
-1 (possibly) () A
-1 (related) () V
-1 (to) () P
-1 (previous radiation therapy) () T
\$
-1 (new plate like opacity) () T
-1 (are) () V
-1 (seen) () V

Figure 7



The image shows a software dialog box titled "Clarit Filter". At the top, there are two buttons: "New Profile" and "Delete Selected Profile". Below these is a list box labeled "Selected Profile Documents" containing a single entry: "005040-121-040500". To the right of the list box is a large text area containing the text "want to buy a GM". To the right of the text area is a vertical slider control labeled "Threshold", with a handwritten "280" next to it. At the bottom of the dialog box are four buttons: "Advanced Options", "Add Entity Type", "OK" (with a checkmark icon), and "Cancel" (with an 'X' icon). A handwritten "282" is next to the "OK" button.

Clarit Filter

New Profile Delete Selected Profile

Selected Profile Documents

005040-121-040500

want to buy a GM

Threshold

280

Advanced Options Add Entity Type OK Cancel

282

Figure 8



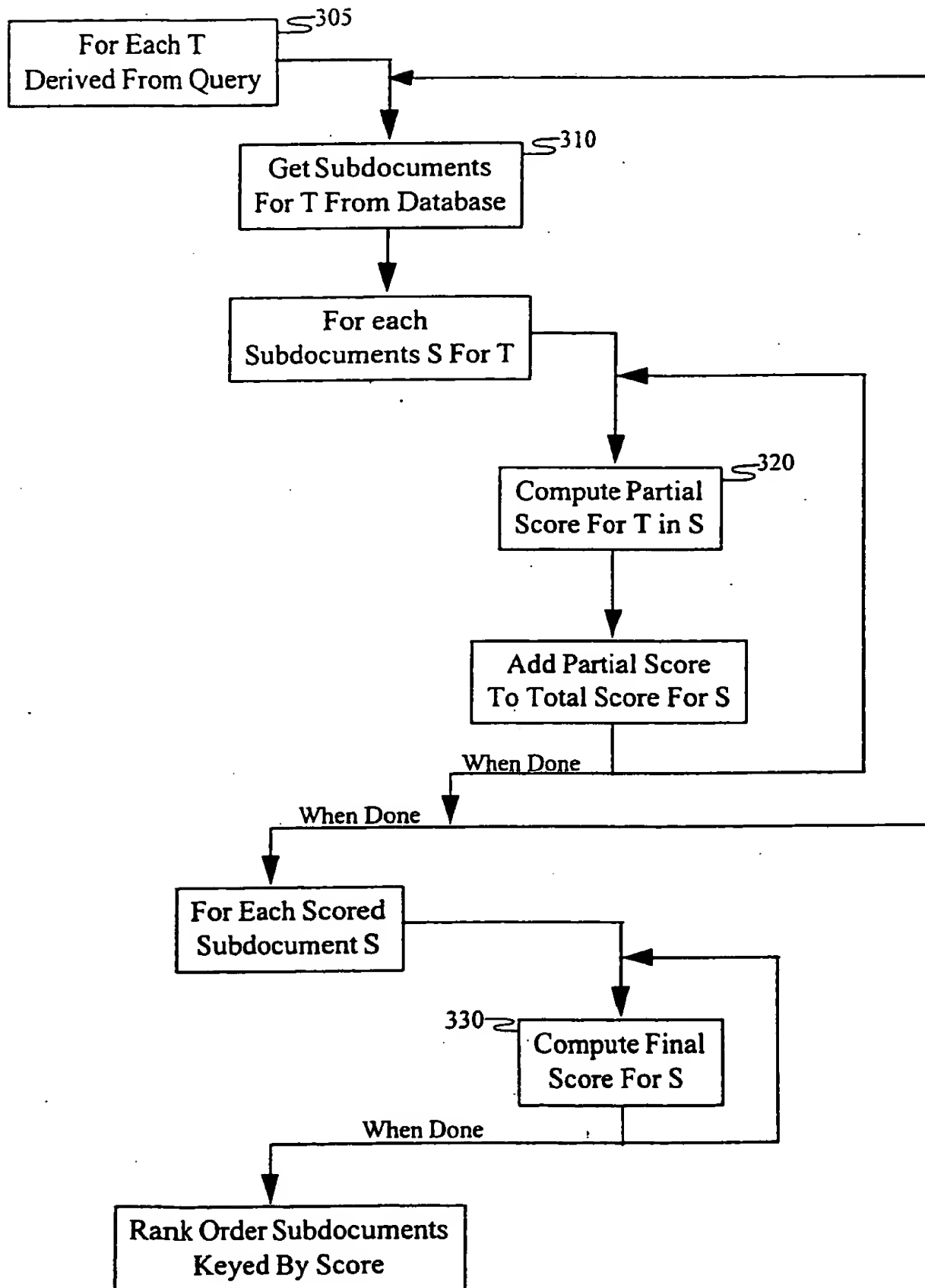

009040" T2T4560

Figure 9

Documents

☐ ROGER GARDENHIRE (23.00)
☐ MOHAMMAD R RAD (23.00)
☐ DANNY L RESTER (23.00)
☐ PETER MARTINEZ (23.00)
☐ WILLIAM E SNELL (23.00)
☐ SADIE M HERNANDEZ (23.00)
☐ PHILIP L PUTSEY (23.00)
☐ RUBEN REYES (23.00)
☐ ALICE BROWN (23.00)
☐ DONALD G RILEY (23.00)
☐ KELLEY K THOMAS (23.00)
☐ JUDITH MORAN (23.00)

286

51 through 100 of 170

Copy << 50 >>

CUS UNDESIDED ON WHAT GM PRODUCT THEY WILE PURCHASE
(300Y)

TITLE_CODE = 450
FIRST_NAME = ROGER
MIDDLE_INI =
LAST_NAME = GARDENHIRE
STADDRESS = 7725 N RODNEY AVE
CUST_CITY = FRESNO
STATE = CA
ZIP = 93722
ZIP4 = 2383
COUNTRY = USA
LANGUAGE = EN
PHONE = 5592761461
SALE_DATE = 19960326
VIN = 3FASP11J6SR217658
MODEL_YEAR = 1995
MODEL = Cutlass
LOCAL_DELI = 0
SELLING_DE = F72491
ASSIGNED_D = F72491
ASSIGNED_F = F72220
ASSIGNED_L = L51034
DISPOSAL_I =
GLOBAL_DEI = A0

288

Figure 10

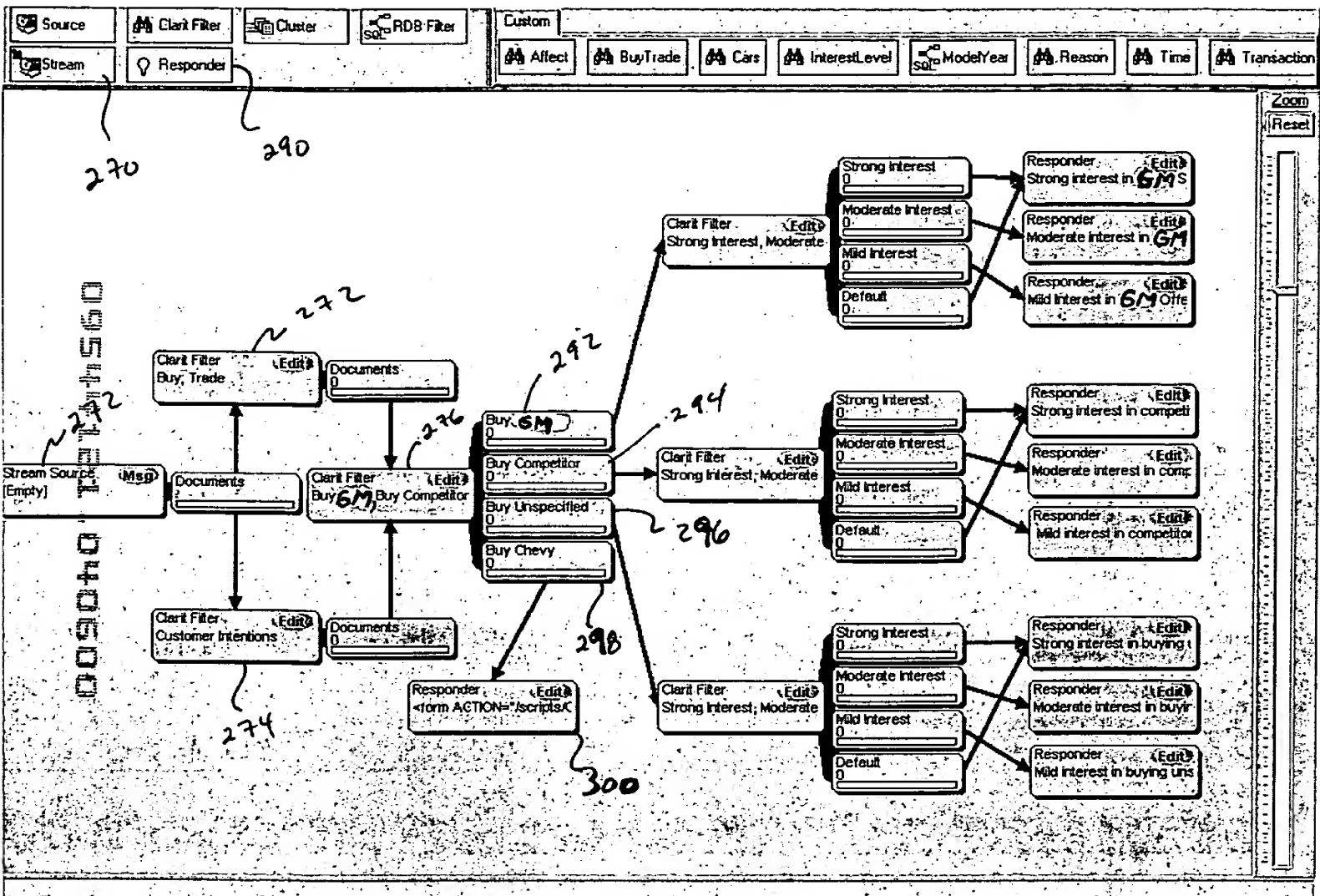

FIGURE 11

